

CLINICAL IMAGE

Vulvar lichen sclerosus in a prepubertal girl

Alexandra Rodrigues^{1,*}, António Jorge Cabral¹, Anabela Faria²
and Ana Marques¹
¹Paediatrics Department, Hospital Dr. Nélio Mendonça, Funchal 9004-514, Portugal, and ²Dermatology Department, Hospital Dr. Nélio Mendonça, Funchal 9004-514, Portugal

*Correspondence address. Paediatrics Department, Hospital Dr. Nélio Mendonça, Funchal 9004-514, Portugal. Tel: +351-92-737-6094; E-mail: alexandrabrod@gmail.com

CASE REPORT

A 7-year-old girl consulted the pediatrician for itching and ecchymosis in the perineum, denying any other symptoms. Perineum examination revealed skin discoloration in the area involving the vulva and perianal region, with areas of ecchymosis (Fig. 1a). The clinical diagnosis of lichen sclerosus (LS) was established, and the patient initiated treatment with topical 0.05% fluticasone propionate ointment once a day for 2 weeks, then on alternate days for an additional 2 weeks. After 4 weeks of treatment the patient's skin lesions and symptoms had subsided completely (Fig. 1b). At re-evaluation 6 months after treatment, the patient remained asymptomatic.

LS is a chronic inflammatory disease of the skin, predominantly affecting the anogenital region. It is more common in female patients (10:1), with two peaks of incidence: prepubertal or postmenopausal [1]. The pathogenesis is unknown, but auto-immune mechanisms seem to be involved [2].

LS may be asymptomatic, but usually manifests as pruritus, pain, burning sensation in the perineum, constipation or urinary symptoms. The presence of ecchymosis and bleeding lesions may raise the suspicion of sexual abuse. The pathognomonic characteristic is the presence of a depigmented lesion in the shape of a 'figure 8', involving the anogenital region.

The chronicity of inflammation can result in scarring, with a disruption of the normal anatomical structures, sensory abnormalities, psychosexual problems and progression to squamous cell carcinoma, specially in adults.

A correct diagnosis and early aggressive treatment are crucial to prevent complications.

Topical steroids are the mainstay of treatment. Potent or very potent topical steroids should be applied once a day for



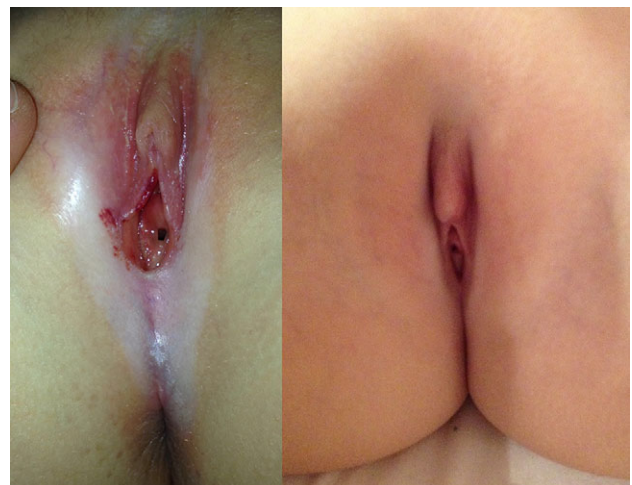

Figure 1: (a) Depigmented lesion (porcelain-white skin) in the shape of a 'figure 8', involving the anogenital region, with areas of ecchymosis. (b) Improvement of the vulvar anogenital region after treatment

6–12 weeks [1, 2], with progressive weaning. Patients should be advised to use emollient as a barrier and as soap substitute and avoid mechanical triggers. LS usually improves at puberty, but may persist into adulthood, a regular follow-up at least until puberty should be maintained [2].

CONFLICT OF INTEREST STATEMENT

None declared.

Received: August 7, 2018. Revised: September 8, 2018. Accepted: September 19, 2018

© The Author(s) 2018. Published by Oxford University Press.

This is an Open Access article distributed under the terms of the Creative Commons Attribution Non-Commercial License (<http://creativecommons.org/licenses/by-nc/4.0/>), which permits non-commercial re-use, distribution, and reproduction in any medium, provided the original work is properly cited. For commercial re-use, please contact journals.permissions@oup.com

REFERENCES

1. Dinh H, Purcell SM, Chung C, Zaenglein AL. Pediatric lichen sclerosis: a review of the literature and management recommendations. *J Clin Aesthet Dermatol* 2016;**9**:49–54.
2. Lewis FM, Tatnall FM, Velangi SS, Bunker CB, Kumar A, Brackenbury F, et al. British Association of Dermatologists guidelines for the management of lichen sclerosis, 2018. *Br J Dermatol* 2018;**178**:839–53.