

IMAGES OF THE MONTH

What is the diagnosis?**Question**

A 5-month-old girl lives on a farm in the country in New South Wales with multiple types of livestock. The property has tank water supply. The infant has been passing large numbers of red, curly, thread-like objects in her nappies for the last few days (see Fig. 1). She is breast-fed, has had some pureed feeds recently, is thriving and her physical examination is normal. Other family members including a toddler sibling are asymptomatic.

What is the diagnosis and how would you treat this 5-month-old infant? (Answer on page 127)

Dr Ameneh Khatami¹

Ms Jennifer L Worrall²

¹Fellow, Department of Infectious Diseases and Microbiology, Children's Hospital at Westmead, Westmead, NSW, Australia and ²Visiting Medical Student, University of Bristol, Bristol, United Kingdom



Fig. 1 Photo of faeces in a nappy from a 5-month-old infant containing thread-like objects.

Conflict of interest: The authors declare no conflicts of interest.

Serpiginous lesion on the foot**Question**

A 7-year-old Portuguese girl presented with a 15-day history of a pruritic, erythematous, serpiginous eruption on the dorsum of the left foot (Fig. 1). She returned from a trip to Brazil where she walked barefoot. She denied any systemic symptoms. What is your diagnosis? (Answer on page 127)

Dr Aristóteles Rosmaninho²

Dr Paulo Coutinho¹

Dr Ines Lobo²

Dr Susana Machado²

¹Pediatrics Department, Hospital CUF, Porto, Portugal

²Dermatology Department, Hospital CUF, Porto, Portugal



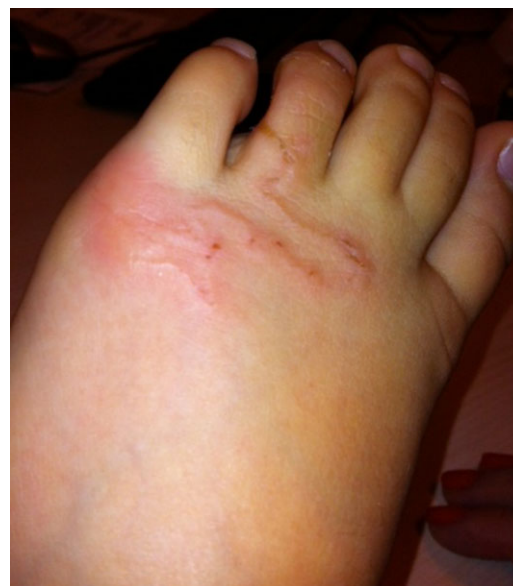

Fig. 1 Serpiginous tract on the dorsum of the left foot.

Conflict of interest: The authors declare no conflicts of interest.