

Case Report

Vulvar Lobular Capillary Hemangioma: A Rare Location for a Frequent Entity

F. Abreu-dos-Santos,¹ S. Câmara,¹ F. Reis,¹ T. Freitas,¹ H. Gaspar,¹ and M. Cordeiro²

¹*Department of Gynecology and Obstetrics, Dr. Nélío Mendonça Hospital, Av. Luís de Camões, Funchal, 9004-514 Madeira Island, Portugal*

²*Department of Pathologic Anatomy, Dr. Nélío Mendonça Hospital, Av. Luís de Camões, Funchal, 9004-514 Madeira Island, Portugal*

Correspondence should be addressed to F. Abreu-dos-Santos; filipaaasantos@gmail.com

Received 25 August 2016; Accepted 24 November 2016

Academic Editor: Julio Rosa-e-Silva

Copyright © 2016 F. Abreu-dos-Santos et al. This is an open access article distributed under the Creative Commons Attribution License, which permits unrestricted use, distribution, and reproduction in any medium, provided the original work is properly cited.

Lobular capillary hemangioma, or pyogenic granuloma, is an acquired hemorrhagic benign vascular lesion of the skin and mucous membranes. The pyogenic granuloma of the vulva is a rare finding and a limited number of case reports are available in the literature. To the best of our knowledge this is the first case described as a single pyogenic granuloma on the vulva.

1. Introduction

Lobular capillary hemangioma or pyogenic granuloma, as it is usually known, is an acquired hemorrhagic benign vascular lesion of the skin and mucous membranes [1–3]. This hypervascularized lesion grows rapidly (in weeks or months) and usually presents as pedunculated or sessile mass, friable polypoid, and exophytic lesion, with a smooth or lobulated surface [1–4].

The pyogenic granuloma (PG) of the vulva is a rare finding and a limited number of case reports are available in the literature [1, 4–6].

2. Case Report

A 51-year-old woman, G3P3, was sent by her attending doctor to our hospital due to an abnormal lesion on the vulvar surface. The patient reported a lesion that initially looked like a small wart but continued growing for 10 months that in the end looked like a small cauliflower. She did not complain of pain but reported that the lesion was uncomfortable and sometimes bled.

On her medical history we notice hypertension and hyperthyroidism, controlled with medication. The gynecologic exam revealed a lobulated reddish malformation, ulcerated on the distal end which was located parallel to the

clitoris, on the upper part of the right labia majora. The lesion was about 2 centimeters long (Figure 1). Her vaginal and cervical exams were normal.

During the office visit we decided to do a wide excision under local anesthesia, and the whole lesion was removed (Figure 2). The specimen was then sent for histopathological examination.

On the follow-up appointment, one month later, the scar was well healed and the patient had no complaints. The histopathological features ruled out vulvar neoplasia and were consistent with ulcerated lobular capillary hemangioma (Figure 3).

3. Discussion

The term “pyogenic granuloma” was first introduced by Hartzell in 1904, and only almost eighty years later was the histological term “lobular capillary hemangioma” introduced by Mills et al. [2]. The etiology of this disease is not yet fully understood. It has been considered to be a reactive hyperproliferative vascular response to a variety of stimuli, more than a true hemangioma [1, 3, 4]. Recently, the likely explanation for the pathogenesis is an excessive local production of tumor angiogenesis factor, as a result of minor trauma or an underlying cutaneous disease [4].

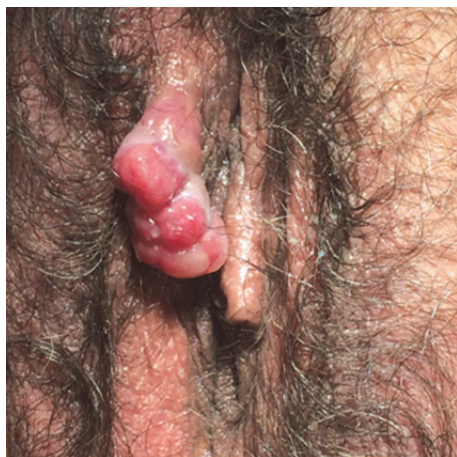

FIGURE 1: Image of the vulvar lobular capillary hemangioma.

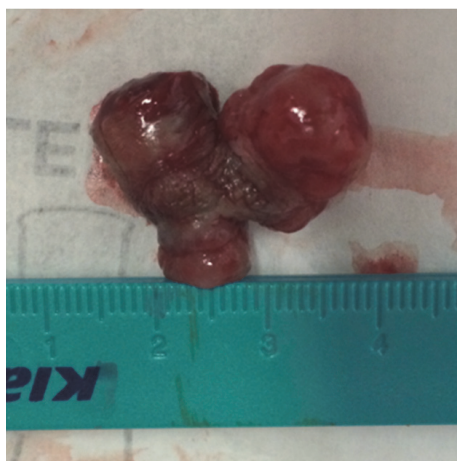

FIGURE 2: Vulvar lobular capillary hemangioma after excision: specimen sent to histopathological examination.

PG is a lesion of the skin and mucous membranes and it can be seen in various locations of the body. A 10-year retrospective analysis of 86 cases from Akamatsu et al. showed that the head and neck area, including the oral cavity and nasal mucosa, were the most commonly affected sites (56%, $n = 46$), followed by the upper limb (22%, $n = 18$), trunk (16%, $n = 13$), and lower limbs (6%, $n = 5$) [2]. On their report no vulvar cases were described.

The vulva is both a dermatologic and a gynecologic organ and, as such, may develop conditions more familiar to dermatologists than to gynecologists [7]. Unfamiliarity with these types of lesions, involving the vulva, can cause confusion with other polypoid lesions on this location [4, 7–10]. When faced with a lesion with such characteristics, it is necessary to consider a differential diagnosis that includes benign vulvar tumors, infectious lesions, skin cancers, and premalignant and malignant tumors [10].

There are various treatment options for PG: surgical excision, cryotherapy, sclerotherapy, curettage followed by electrocauterization, lasers, 5% imiquimod cream, and microem-bolization [2, 3]. Recently, there were reports of the use of a



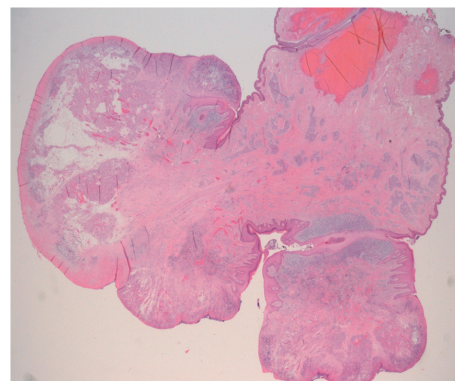

(a)



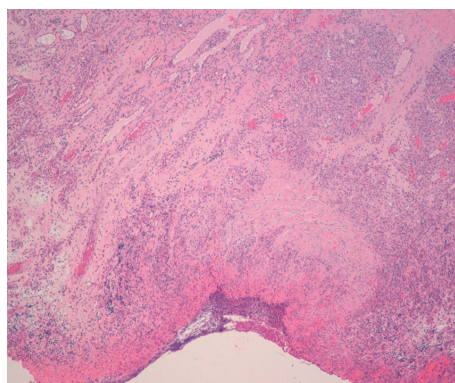

(b)

FIGURE 3: (a) View of the lesion with magnifying glass technique; (b) low power view (H&E 40x) showing the small vessels and ulceration of the lesion.

new topical treatment option, timolol, apparently with minimal adverse effects, easy administration, and good cosmetic outcomes [11, 12]. However, it may not be effective in all cases [11]. No vulvar cases of timolol use have been described.

Surgical excision and primary closure are associated with low recurrence rates among surgical treatments, being the most advised one. Besides that, it has some additional advantages, considering it is a single step treatment and the lesion can be sent to pathological evaluation [4]. Cryotherapy also has a low recurrence risk and, among the nonsurgical treatment options, is a good choice to sensitive areas like the face and neck [2, 3].

From the very few pyogenic granulomas of the vulva reported in the literature we only found cases of multiple PGs. So, to the best of our knowledge, ours is the first case described as a single pyogenic granuloma on the vulva.

Competing Interests

The authors declare that there is no conflict of interests regarding the publication of this paper.

References

- [1] D. C. Arikan, G. Kiran, H. Sayar, B. Kostu, A. Coskun, and H. Kiran, "Vulvar pyogenic granuloma in a postmenopausal woman: case report and review of the literature," *Case Reports in Medicine*, vol. 2011, Article ID 201901, 3 pages, 2011.
- [2] T. Akamatsu, U. Hanai, M. Kobayashi, and M. Miyasaka, "Pyogenic granuloma: a retrospective 10-year analysis of 82 cases," *Tokai Journal of Experimental and Clinical Medicine*, vol. 40, no. 3, pp. 110–114, 2015.
- [3] F. Akbulut, T. Akbulut, F. Kucukdurmaz, E. Sonmezay, A. Simsek, and G. Gurbuz, "Huge pyogenic granuloma of the penis," *Case Reports in Urology*, vol. 2015, Article ID 263168, 2 pages, 2015.
- [4] S. Gupta, B. D. Radotra, and B. Kumar, "Multiple, genital lobular capillary haemangioma (pyogenic granuloma) in a young woman: a diagnostic puzzle," *Sexually Transmitted Infections*, vol. 76, no. 1, pp. 51–52, 2000.
- [5] A. Patrizi, I. Neri, E. Guareschi, and G. Cocchi, "Multiple pyogenic granuloma involving female genitalia: a rare entity?" *Pediatric Dermatology*, vol. 21, no. 5, pp. 614–615, 2004.
- [6] M. Satoh and T. Yamamoto, "Genital pyoderma gangrenosum: report of two cases and published work review of Japanese cases," *Journal of Dermatology*, vol. 40, no. 10, pp. 840–843, 2013.
- [7] D. S. Heller, "Benign papular lesions of the vulva," *Journal of Lower Genital Tract Disease*, vol. 16, no. 3, pp. 296–305, 2012.
- [8] B. Abdullgaffar, T. R. Keloth, L. G. Raman et al., "Unusual benign polypoid and papular neoplasms and tumor-like lesions of the vulva," *Annals of Diagnostic Pathology*, vol. 18, no. 2, pp. 63–70, 2014.
- [9] D. S. Heller, "Benign Tumors and Tumor-like Lesions of the Vulva," *Clinical Obstetrics and Gynecology*, vol. 58, no. 3, pp. 526–535, 2015.
- [10] V. A. Maldonado, "Benign vulvar tumors," *Best Practice & Research: Clinical Obstetrics and Gynaecology*, vol. 28, no. 7, pp. 1088–1097, 2014.
- [11] D. Gupta, N. Singh, and D. M. Thappa, "Is timolol an effective treatment for pyogenic granuloma?" *International Journal of Dermatology*, vol. 55, no. 5, pp. 592–595, 2016.
- [12] L. Wine Lee, K. L. Goff, J. M. Lam, D. W. Low, A. C. Yan, and L. Castelo-Soccio, "Treatment of pediatric pyogenic granulomas using β -adrenergic receptor antagonists," *Pediatric Dermatology*, vol. 31, no. 2, pp. 203–207, 2014.

